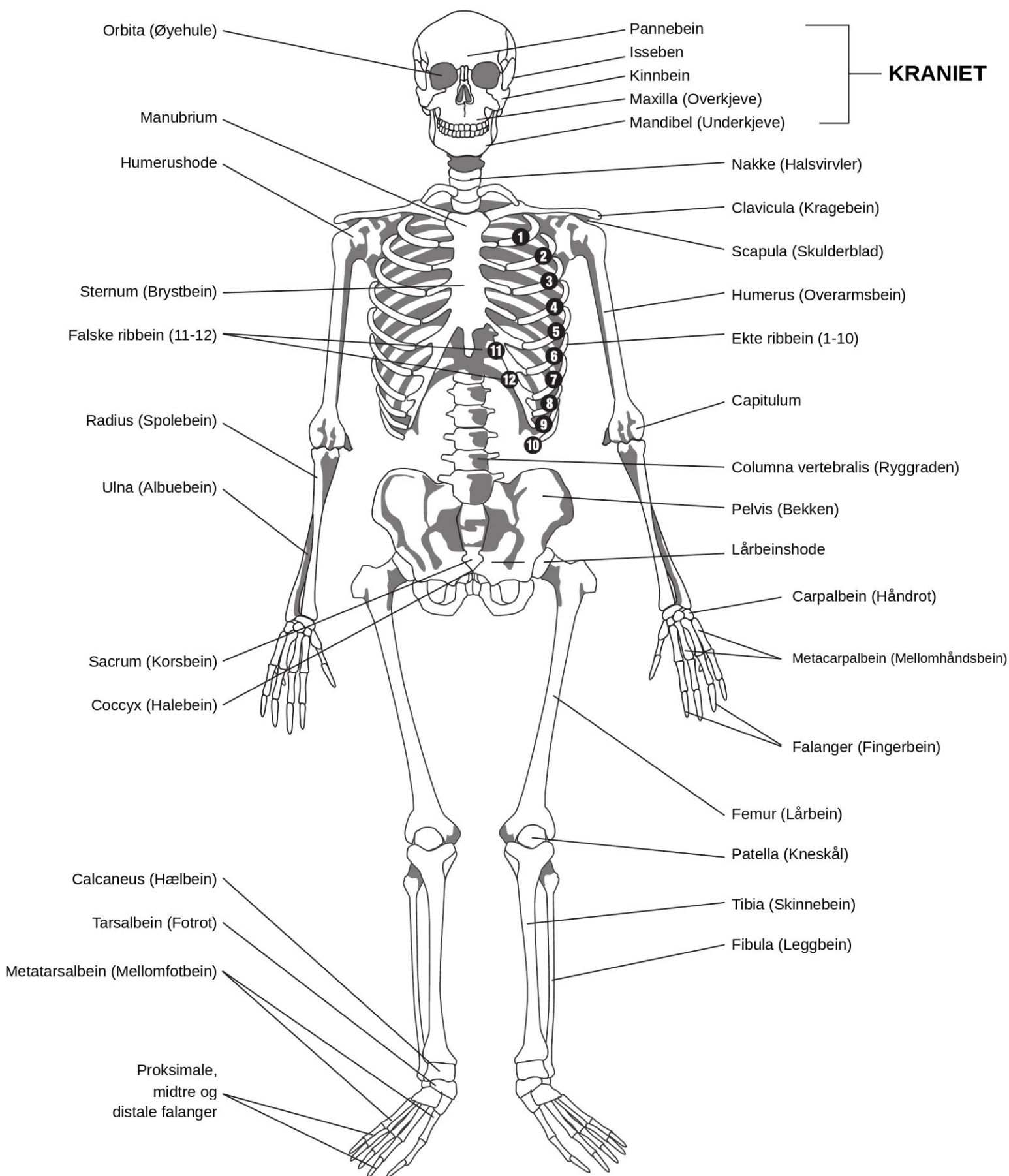
## KRANIET

Øyehule (Orbita)  
Overkjeve (Maxilla)  
Underkjeve (Mandibel)



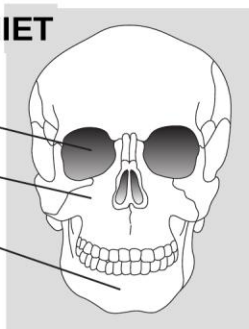

## ARMKNOKLER

Skulderblad (Scapula)  
Overarmsbein (Humerus)



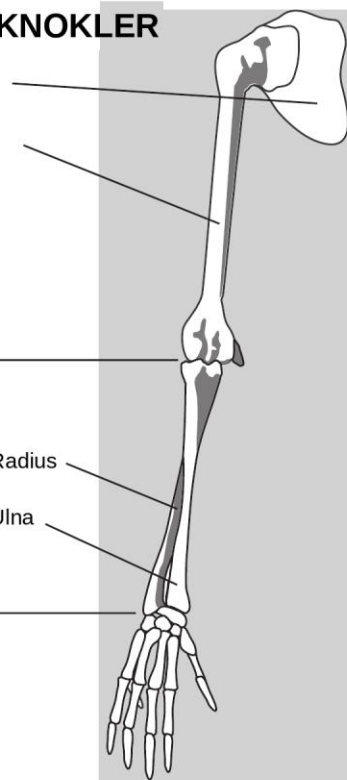

Cervikale  
spinalnerver

Torakale  
spinalnerver

Lumbale  
spinalnerver

Sakrale  
spinalnerver

## Mellomvirvelskiver



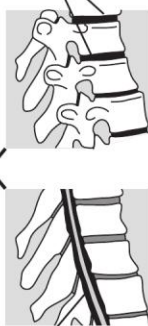

Virvelarterien

Sacrum (Korsbein)

Coccyx (Halebein)

## HÅNDKNOKLER

Fingerbein (Falanger)  
Fingre  
Mellomhåndsbein (Metacarpalbein)  
Håndrot (Carpalbein)



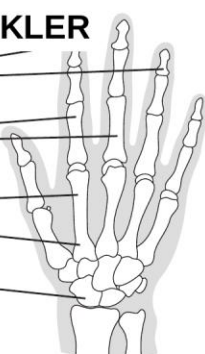

## BEINKNOKLER

Lårbein (Femur)

Kneskål (Patella)

Leggbein

Tibia (Skinnebein)

Fibula (Leggbein)

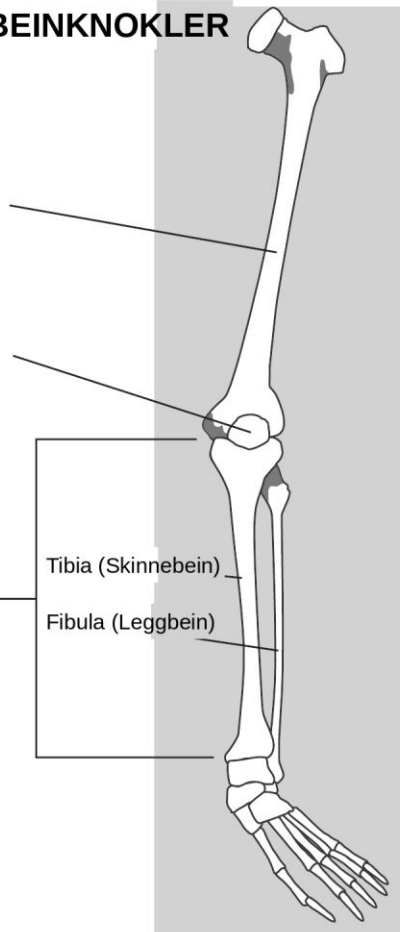

## FOTKNOKLER

Tåbein (Falanger)  
Tær  
Mellomfotbein (Metatarsalbein)  
Ankel (Tarsalbein)

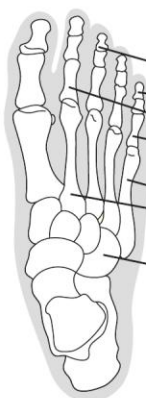

There are a total of 206 bones in the human body



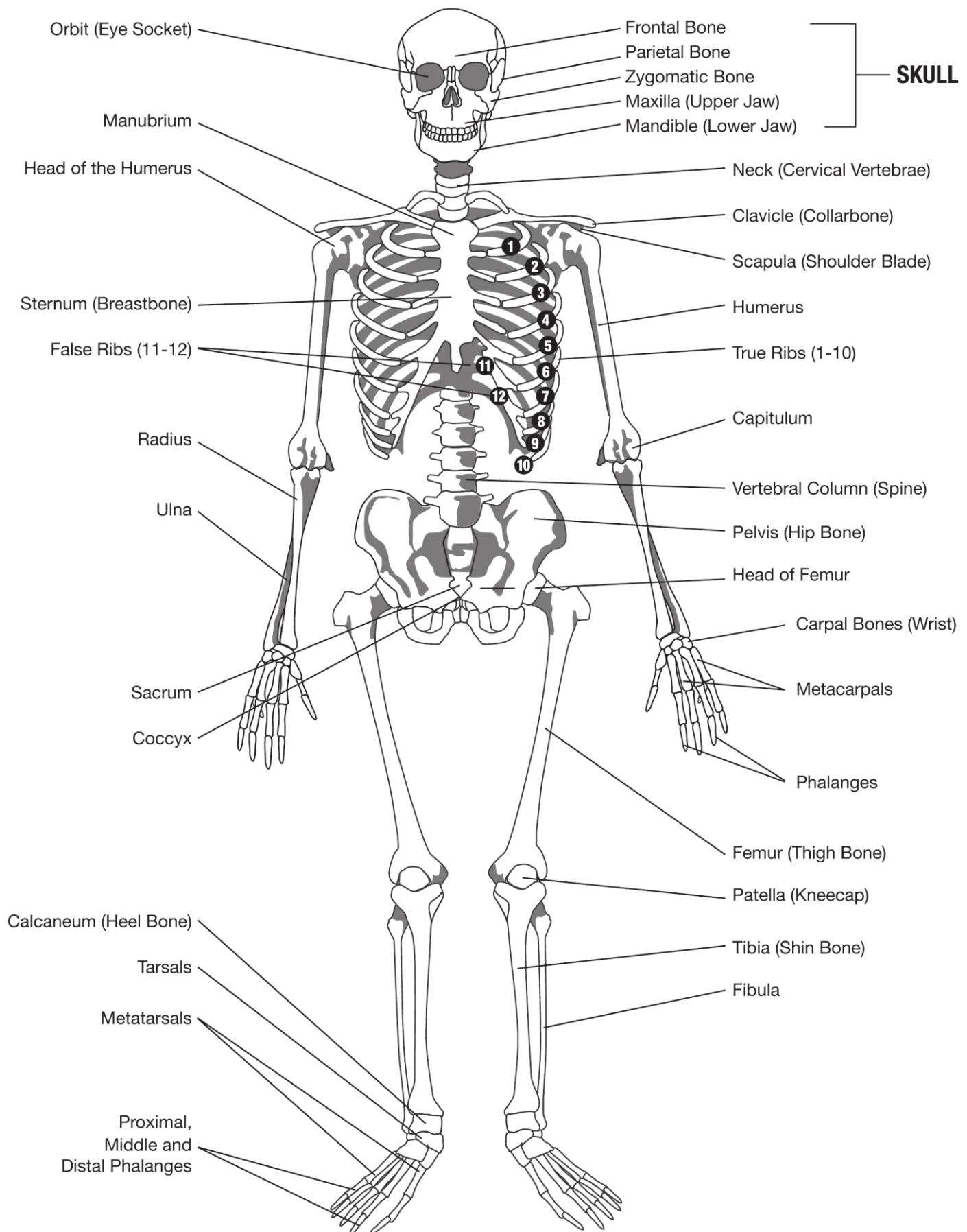

## SKULL

Eye Socket (Orbit)  
Upper Jaw (Maxilla)  
Lower Jaw (Mandible)

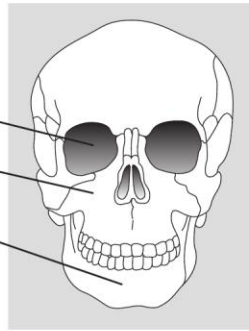

## ARM BONES

Shoulder Blade (Scapula)  
Upper Arm Bone (Humerus)

Forearm Bones

Radius  
Ulna



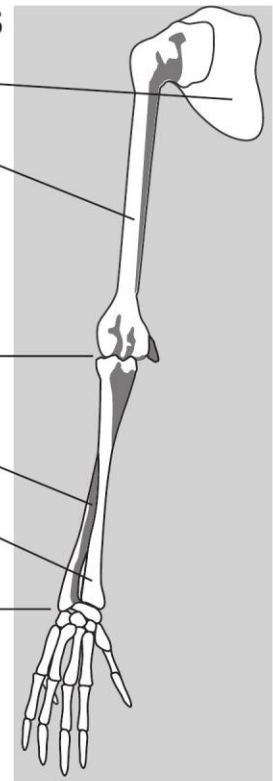

Cervical  
Spinal Nerves

Thoracic  
Spinal Nerves

Lumbar  
Spinal Nerves

Sacral  
Spinal Nerves

Intervertebral Discs

Vertebral Artery

Sacrum

Coccyx



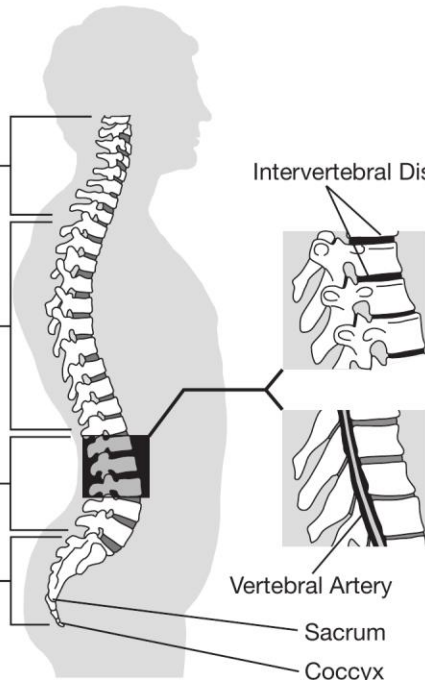

## LEG BONES

Thigh Bone (Femur)

Kneecap (Patella)

Shin Bones

Tibia  
Fibula



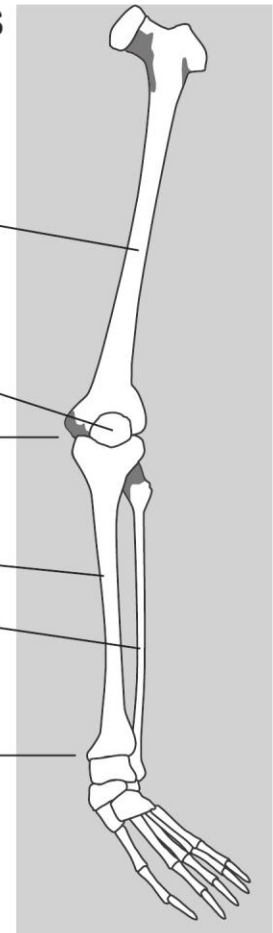

## HAND BONES

Phalanges of the hand

Fingers

Metacarpals

Wrist (Carpal Bones)



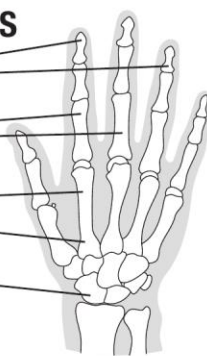

## FOOT BONES

Phalanges of the foot

Toes

Metatarsals

Ankle (Tarsal Bones)

